

# CASE ALHYDRAN and BAPSCARCARE: Surgical Intervention

## 1. Case study description

patient age	63 years
gender	female
cause	resection of abscess on palmar side of the wrist
therapy after care	start 12 days after surgical intervention during the day; ALHYDRAN 3 times a day, a very thin layer during the night; BAPSCARCARE S

## 2. Evolution of the wound



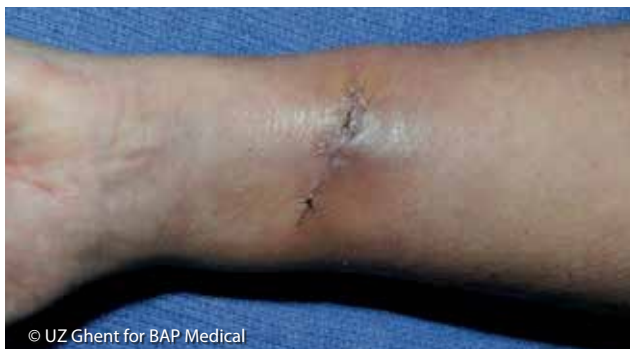

© UZ Ghent for BAP Medical

12 days after surgery, start with ALHYDRAN / BAPSCARCARE treatment



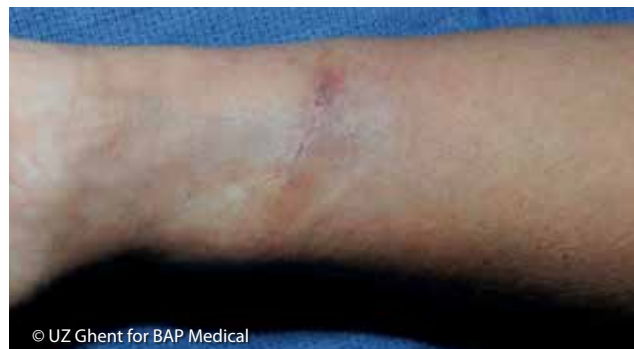

© UZ Ghent for BAP Medical

After 1 month of treatment



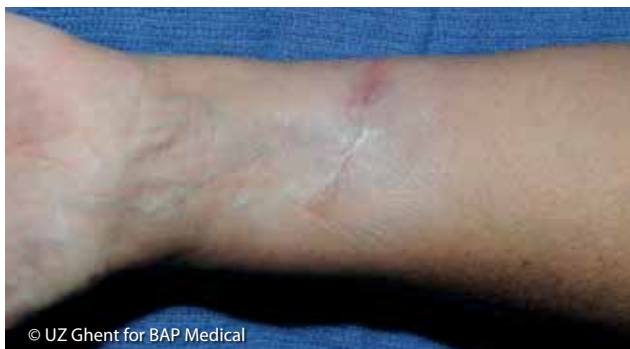

© UZ Ghent for BAP Medical

After 3 months of treatment



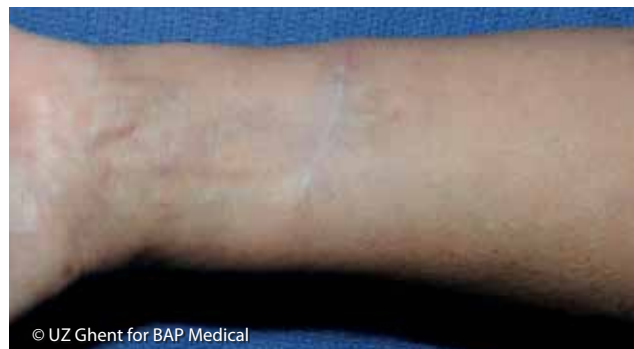

© UZ Ghent for BAP Medical

After 9 months of treatment

## 3. Conclusions medical team

- Removal of sutures after 12 days and immediately start of treatment
- The combination of a thin silicone sheet during the night and ALHYDRAN during the day resulted in complete scar maturation within 9 months

Case study: H. Hoeksema, Department of Plastic and Reconstructive Surgery, University Hospital of Ghent, Belgium