Case ALHYDRAN: Multiple actinic keratosis

1. Case study description

patient age	81 years
gender	male
	- actinic keratosis of the scalp
diagnosis	- day 1 after PDT, patient was seen during an emergency consultation with serious reactions:
	inflamed erythema, erosions, crusting
treatment	a single session of 5-ala PDT
therapy after care	ALHYDRAN twice daily

2. Evolution of the skin

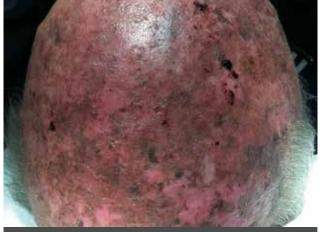

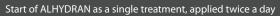

3. Conclusions medical team

- Treatment with ALHYDRAN gives a good and quick clinical improvement (within a week)

4. Patient experience

- Complaints of pain disappeared within 48 hours

MEDICAL CARE FOR THE SKIN

- ALHYDRAN had a cooling effect

Case study: Dr R. Ceulen, Dermatologist, Albert Schweizer Hospital, Dordrecht, the Netherlands



BAP Medical B.V. BAPMEDICAL P.O. Box 531, NL-7300 AM Apeldoorn, the Netherlands Phone +31 (0)55 355 25 80 Fax +31 (0)55 355 91 98

www.bap-medical.com info@bap-medical.com

001

